## A New Splint Design for the Thumb CMC Joint

### Authors: Judy Colditz Nettie Koekebakker

NOTE TO THE READER: In this paper the terms: 1) splint 2) orthosis and 3) brace are used interchangeably since common usage varies throughout the world.

#### **THUMB CMC JOINT & OSTEOARTHRITIS**

The thumb trapeziometacarpal joint, also called the thumb carpometacarpal (CMC) or basal joint, is the most common site of upper extremity surgery due to disabling osteoarthritis.<sup>1-4</sup> The articulation of the first metacarpal bone with one surface of the trapezium is the locus of this common pathology. The incongruous contours of these two shallow saddle-shaped joint surfaces provide no intrinsic osseous stability, requiring the ligaments and muscles to assume responsibility for stability to prevent translation during loading.<sup>1</sup> Additionally, the base of the first metacarpal is approximately 34% larger than that of the trapezium which concentrates pressure on the trapezial surface.<sup>5-9</sup>

To allow the normally large range of motion of the thumb CMC joint, a loose but strong joint capsule is required. The inherent joint mobility diminishes the joint stability.<sup>10,11</sup> Of the seven ligaments that maintain the

relationship between the base of the first metacarpal and the trapezium, the deep anterior oblique ligament (also commonly called the beak ligament) is considered the most important

The insufficient beak ligament allows the metacarpal base to move dorsally in relationship to the trapezium.

stabilizing ligament. It is primarily responsible for preventing dorsal translation of the metacarpal on the trapezium. With ostearthritis, the beak ligament becomes insufficient and the metacarpal base moves dorsally in relationship to the trapezium.

Osteoarthritis, also called degenerative joint disease, is a noninflammatory type of arthritis marked by degeneration of the articular cartilage, overgrowth of bone at the margins, and changes in the synovial membrane. Usually not as severe as rheumatoid arthritis, osteoarthritis is considered part of the normal aging

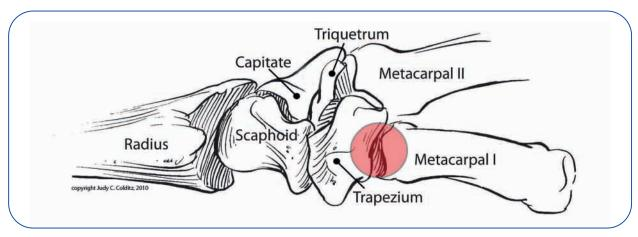

Figure 1; Radial view of the hand illustrating the carpometacarpal joint (highlighted).

## Osteoarthritis is part of the normal aging process, involving joints that receive the most stress.

process, and is most likely to involve the joints that receive the most use or stress over the years.<sup>12</sup> Symptoms of osteoarthritis may include joint pain,

tenderness, stiffness or in-

stability. CMC osteoarthritis causes increased laxity of the joint capsule, creating the common clinical compliant of pain with resisted thumb motion, particularly forceful pinching. Movement of one bone end against the opposing joint surface creates pain.<sup>13</sup>

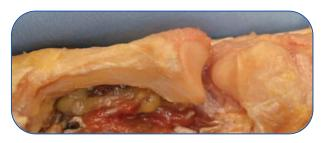

Figure 2: Photo of the thumb CMC joint surfaces

Thumb CMC joint osteoarthritis is believed to result from chronic stress to this incongruent joint. Strong association exists between excessive basal joint laxity and the development of premature degenerative changes.<sup>4</sup> With minimal inherent bony stability, the CMC joint is dependent upon a force couple of muscle tension and passive ligament tension for stability. Of the eight muscles which influence thumb CMC joint motion three of

## The common deformity is flexion and adduction of the first metacarpal.

the extrinsic muscles (abductor pollicis longus, extensor pollicis brevis and extensor pollicis longus) are relatively inefficient extensors and abductors at

the CMC joint. In contrast, three of the four thenar muscles pull the first metacarpal head toward the palm (into flexion), and thus the balance of motion is loaded toward flexion. This muscle force inequality explains the most common direction of deformity of the first metacarpal: flexion and adduction.

#### **DIAGNOSIS / EARLY RECOGNITION**

Individuals with thumb CMC osteoarthritis experience pain within the joint, tenderness to palpation, and/or excessive laxity of the joint or joint stiffness, and have difficulty accomplishing tasks which require forces that load the joint. Both repetitive and resistive home and work activities may exacerbate symptoms. Common complaints are pain with tasks such as twisting open a jar lid, turning a key in a lock or turning doorknobs, sustained pinching or writing, picking up a large book, holding a cup of tea/coffee, doing needlework, carrying an object that weighs more than 4.5 kg (10 lbs.), and using scissors.<sup>1, 2, 14,15</sup> Grip strength is diminished in those with symptomatic hand osteoarthritis.<sup>14</sup>

The diagnosis of CMC joint osteoarthritis is made based on pain complaints consistent with CMC osteoarthritis, positive clinical examination, and radiographic findings. Clinical examinations commonly used may include CMC joint palpation which indicates joint inflammation, the grind test which evaluates the quality of the articular surfaces, the crank test which both evaluates the joint quality and translational laxity, the distraction test where a pain response indicates joint inflammation and volar compression of the first metacarpal base which also indicates joint inflammation.<sup>4,6,16</sup> In addition

to a positive response to some or all of these tests, it must be ruled out that pain is coming from compression of the median nerve or inflammation of the tendons in the first dorsal compartment (De

Non-surgical treatment must be based on functional/pain complaints, not radiographic findings.

Quervain's tenosynovitis) or another cause. Although x-ray findings confirm the diagnosis when clinical exam is positive, radiographic evidence may be present without accompanying symptoms.<sup>1,17</sup> Since there is poor correlation between radiographic severity and clinical symptoms, non-surgical treatment must be based on functional/pain complaints rather than radiographic findings.

#### INCIDENCE

Osteoarthritis (OA) of the thumb CMC joint is particularly prevalent in postmenopausal women, <sup>18, 19</sup> many of whom already have normal laxity of this joint.<sup>4</sup> From 25-40% of individuals over the age of 55 have radiographic evidence of CMC osteoarthritis.<sup>2, 3, 20</sup> Contact forces are greater in females due to fact that male joint surfaces are more congruent,<sup>21</sup> creating an approximate ratio of 1 in 4 women and 1 in 12 men in older age groups. <sup>1, 15, 17, 18, 22, 23</sup>

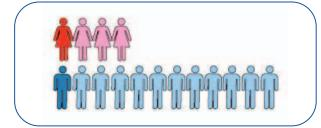

Figure 3: One in four women and one in 12 men over age 70 have osteoarthritis of the thumb CMC joint.

## Pain and disability are strongly associated with osteoarthritis of the thumb CMC joint.

As age increases, both the frequency and severity of hand OA increases up to 80% of those over 70+.<sup>24-26</sup> Obesity also appears to be a strong correlation with symptoms.<sup>20, 23</sup> Although

epidemiological studies of hand osteoarthritis are few, one study identified those with symptomatic osteoarthritis as 17% of women and 9% of men. Of the joint sites where osteoarthritis is seen in the hand, pain and disability is strongly associated with presence of osteoarthritis at the thumb base joint.<sup>22</sup>

#### **BIOMECHANICS**

As osteoarthritis develops, the already slack capsule of the thumb CMC joint becomes excessively lax as the beak ligament loses its ability to checkrein dorsal translation of the metacarpal on the trapezium.<sup>4</sup> When the

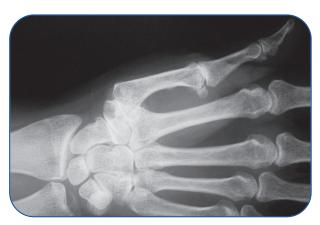

Figure 4: X-ray of classic CMC joint deformity: the distal end of the first metacarpal moves toward the palm and the proximal end shifts dorsally.

thenar muscles contract during pinch, the first metacarpal tilts; i.e. the distal end moves toward the palm and the proximal end shifts dorsally. It is this shift of motion, even though perhaps slight, which creates pain. A progressive deformity of the thumb CMC joint ultimately modifies the pull on the thumb MP joint, creating secondary problems of imbalance at this joint.<sup>19, 27</sup> If one imagines the thumb as a tent pole to be stabilized, three evenly spaced guy wires with identical tension are needed. During pinch, the thumb muscles must provide this precarious balanced posture to transmit the force of pinch

evenly to the base joint. Pellegrini describes the challenge of treating thumb CMC joint osteoarthritis: "To reconcile and satisfy

# Mobility and stability are competing goals.

the competing goals of providing stability and mobility to the trapeziometacarpal articulation."<sup>28</sup> This goal is the challenge of any splinting of the thumb CMC joint that allows continued functional use of the thumb.

#### SPLINTING/BRACING

Splinting/bracing of the osteoarthritic thumb CMC joint is considered "the mainstay of conservative care,"1 and relieves pain in patients with osteoarthrtis of the first CMC joint.<sup>1-3, 15, 17, 24, 29-40</sup> When splinting is combined with activity modification and non-steriod anti-inflammatory medication, Berggren, et al showed that 70% of patients at 7 months no longer required surgical intervention.<sup>2, 31</sup> At 1 year follow-up Boustedt, et al found the group given splints/braces (worn day and night), joint protection instruction, heat, and home exercise significantly decreased pain and stiffness and improved in daily activities compared to a control group given only joint protection instruction. Hand grip strength also increased 27% as compared to 17% increase in control group.<sup>30</sup> Both the National Collaborating Centre for Chronic Conditions in the United Kingdom and the evidence-based European League Against Rheumatism (EULAR) recommends splints/braces as part of thumb CMC osteoarthritis treatment. 13, 29

The focus of splinting/bracing the thumb CMC joint may be to:

 Decrease inflammation by providing rest and immobilization  Decrease pain by providing stability during activities that load the joint.

In some cases splints/braces can achieve both purposes.

#### Immobilization

Immobilization splinting that is used to decrease inflammation rarely allows functional use of the thumb. These splints incorporate the wrist and/or the MP joint of the thumb in addition to the CMC joint.<sup>1,2, 15, 17, 30, 32,</sup> <sup>39</sup> Tolerance and compliance are often questioned since individuals cannot accomplish daily tasks with these splints.<sup>2</sup> Additionally, prolonged use of the splint is not

## Immobilization splinting rarely allows functional use of the thumb.

desirable due to the likely disuse atrophy of the thenar muscles.<sup>36, 39</sup> Because of the functional limitations such splints impose, these splints/braces are

often worn only at night, although this may follow a relatively short initial period of full time wear.<sup>36</sup>

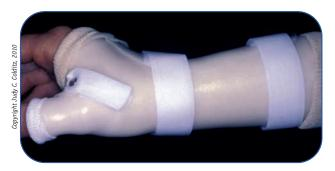

Figure 5: An immobilization splint prevents functional use of thumb and/or the wrist.

Designs which incorporate adjacent joints are deemed necessary by many because the common three-point pressure design is not possible at the thumb CMC joint. The small size of the trapezium coupled with the inability to surround the thumb CMC joint makes it impossible to apply a stable three point splint. Thus motion of the thumb CMC joint is commonly limited by capturing other adjacent joints.

#### **Dynamic Stability**

Inflammation results from excessive motion that occurs at the CMC joint. If motion is minimized, both pain and inflammation are diminished. In contrast to an immobilization splint, a dynamic stability splint focuses on

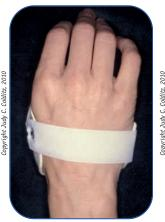

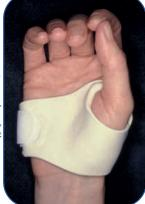

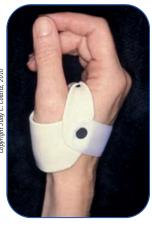

Figure 6: A small custom molded splint/orthosis that only includes the thumb CMC joint.

preventing excessive motion during load which also serves to check the progressive deformity of dorsal translation. The splint is designed to provide stability by applying an external substitute for the inadequate beak ligament.

A smaller splint design that includes only the thumb CMC joint can provide dynamic stability. Individuals prefer a short splint.<sup>34</sup> Since greater periods of splint wear decrease pain,<sup>30, 32, 38, 39</sup> splints/braces that do not impede daily activities allow longer periods of wear.

A thumb CMC splint/orthosis that only includes the first CMC joint provides dynamic stability by use of a *pseudo-hydraulic environment* principle.<sup>41</sup> This principle (identified by Sarmiento who first applied it to fracture bracing of long bone fractures) provides stability to a bone via the pressure created by contained contracting muscles. As contracting muscles become larger in circumference an external containment device limits muscle expansion and the expansion force is directed inward, increasing the pressure which stabilizes the bone within the contained space.

In the thumb CMC joint, stability is accomplished by conformed molding around the thenar eminence when the muscles are relaxed. During hand use when the muscles contract and attempt to increase in bulk, the pressure is directed inward to stabilize the first metacarpal, maximizing the immobilization effect of

## When the thumb muscles increase in bulk within the splint, they stabilize the first metacarpal.

the splint during active use. Since pain at the CMC joint is primarily present during active loading, this splint immobilizes the CMC joint during active pinch/ grasp, because it depends on active thenar muscle

contraction. Since symptom severity is influenced by loading of the joint during use,<sup>42</sup> a splint which limits translation of the metacarpal when the joint is loaded will be more effective than a splint that immobilizes but prevents use of the thumb. Since wrist motion does not create pain with thumb CMC joint osteoarthritis,<sup>2</sup> wrist immobilization is not necessary.

Activities requiring pinch are the primary cause of thumb CMC joint symptoms.<sup>4</sup> Since the smaller splint design leaves the critical digital sensory area free, it does not impede pinching, fingering, handling or gripping activities. Since the thenar muscles are active while in this splint, concerns about disuse atrophy of the thenar muscles is eliminated.

Unlike most splints applied to joint/s, this CMC splint cannot be worn too long or too much. The problem at

the thumb CMC joint is one of excessive motion. It would be ideal if the splint was worn enough for the joint to "stiffen" and have greater stability. Inclusion of the wrist has been common prac-

Disuse atrophy of the thenar muscles does not occur in the dynamic stability splint: the muscles are active in the splint.

tice in the past and therefore many contend that any splint for the thumb CMC joint must cross the wrist for adequate stabilization. Others report pain control with this smaller splint design that excludes all joints but the thumb CMC. <sup>33, 34, 43, 44</sup>

Following the initial period of post-operative immobilization, a small dynamic stabilization splint such as described above may also be appropriately used after surgical procedures to the CMC joint. The splint maintains the ideal posture of the first metacarpal while allowing increasing strength of the thenar muscles in the ideal position during functional use, preparing the individual for effective weaning from external support. Additionally, this small splint design allows continuing use of the hand while protecting the healing capsule following a sprain/strain injury to the thumb CMC joint.

## DEVELOPING A SPLINT/ORTHOSIS TO SOLVE THE PROBLEM

Having identified the widespread need for an effective splint/brace to reduce pain at the thumb CMC joint with osteoarthritis, Nea International by / Push Braces

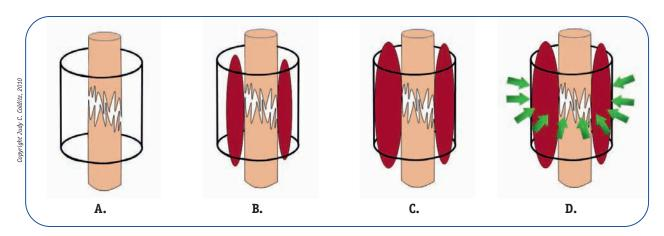

Figure 7: The dynamic stabilization splint creates a pseudo-hydraulic environment which was originally used to stabilize long bone fractures: A. A cylinder contains the area to be stabilized. B. The relaxed muscles almost fill the space C: The contracted (expanded) muscles completely fill the space within the cylinder and D: The expanded muscles create internal pressure which prevents the bone ends from moving.

[Maastricht, the Netherlands] began development of a unique splint design. Previously intimately fitted braces were possible only by application of a custom molded device.<sup>43, 44</sup> Because of the varying skill of those applying custom molded splints, often frequent adjustments of custom molded splints are necessary for maximum comfort.<sup>36</sup> Low temperature thermoplastic materials used for these splints are relatively rigid when molded. A successful splint mandates precise fit, longterm durability, a surface which does not easily abrade or become unsightly, and tolerance to high temperatures such as being left in an automobile in hot weather.

The challenge in designing a splint/brace is to meet the goal of allowing maximum mobility while providing precise stability for a variety of hand sizes. To develop the ideal splint design for this problem, Push consulted with recognized experts. Following input from the experts on important requirements of the design, the Push design team developed prototypes which were sent to the experts for critical evaluation and scoring.

#### Criteria for the Push Brace Design Process

The following criteria were required by Push Brace:

#### Made of materials that:

- Are durable and will not break or crack
- Are relatively flexible to minimize edge pressure but also relatively stiff when in a curved contour
- Minimize surface abrasion
- Tolerate heat
- Are easily cleaned
- Are antimicrobial.

#### Designed so the brace:

- Is adjustable to individual thenar eminence contour and size
- Is easily applied and removed with one hand without applying torque to the thumb CMC joint
- Provides support to the thumb CMC joint but does not impede any other joint movement
- Minimizes pressure areas regardless of underlying contour.

#### Meets the criteria of:

- Effectively controlling thumb CMC joint pain
- Being well tolerated when worn for long periods
- Being preferable to custom molded design/s or other commercial designs for this problem
- Being cost-effective for individuals with this problem.

#### **Final Design**

The Push design evolved to a molded base design made of thermoplastic polyurethane (TPU) into which a multi-curved contoured aluminum insert was specifically positioned around the thenar eminence. After the splint is applied to the hand with the thumb metacarpal bone positioned with a slight open angle relative to the second metacarpal, the aluminum insert is manually



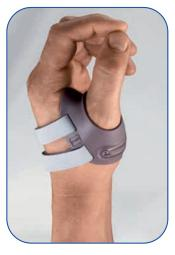

Figure 8: The Push CMC brace showing the adjustable metal insert that stabilizes the first metacarpal but leaves all other joints free to move.

compressed to fit the thenar eminence *while the muscles* are relaxed. This snug fitting creates the pseudo-hy-

## The aluminum insert is fitted to the thenar area while the muscles are relaxed.

draulic environment which stabilizes the thumb during active pinch/grip. The shape of the molded base covers a minimal amount of the palmar surface and does not impede motion of the thumb MP joint or the

wrist joint. The edges of the material are flexible, preventing sharp edge pressure seen in many custom molded splints. The double straps run through a slot in the base material, allowing easy application/removal and application of snug tension upon closure. The criteria list was fully met by the final design.

#### FIELD TESTING OF FINAL PUSH CMC BRACE DESIGN

#### **Field Test**

A field test was conducted with the final Push CMC prototype by Nettie Koekebakker at 4hands, a private outpatient hand therapy clinic in Amsterdam, the Netherlands. The study included 13 patients with a mean age of 52.8 years who were diagnosed with thumb CMC osteoarthritis and already being treated in the clinic. Nine patients had a diagnosis of thumb CMC osteoarthritis, three had recently undergone thumb CMC arthroplasty surgery and one had thumb CMC instability/laxity. These patients were already wearing a previously fitted custom molded thermoplastic splint, which supported the thumb CMC joint and also included the thumb MP joint. The patients had been advised to wear the splint during daily repetitive and resisted home or work activities that would increase pain without wearing a splint but not wear the splint at night. All patients received joint protection instruction, advice on how to use their hand optimally during daily activities, and instruction for home exercises. Home exercises were performed 2-3 times a day and included strengthening of the intrinsic thumb muscles and active isometric pinch grip exercises with a balanced arch.

At the beginning of the field test the Push CMC prototype was fitted and all patients were asked to wear the prototype for 6 weeks using the same wearing protocol as the splint they had been using previously. At the time the splint was fitted, the following information was recorded:

- Visual Analogue Scale (VAS) Score for pain (score range 0 -10) <sup>45</sup>
- Thumb opposition (according to the 0-10 Kapandji opposition score) <sup>46</sup>
- Maximal voluntary isometric grip strength without brace (Jamar hand held dynamometer) <sup>47-48</sup>
- Maximal voluntary isometric two-point, tripod and key pinch strength without brace (pinch gauge) <sup>48</sup>
- Self-report questionnaire that records physical function and symptoms.

In addition, during the field test the patients were asked to maintain a written diary in which they noted their daily experiences with the brace.

#### **Results of Field Test**

After wearing the Push CMC prototype for 6 weeks all assessments were repeated. Grip and pinch strength were measured while wearing the brace. Comfort level and user friendliness of the thumb splint were evaluated with a questionnaire specifically designed for this study (Table 1) and the participants were asked to assign a final score of the brace on a visual analogue scale (0-10). (Table 2) For all participants the wearing schedule was different. A dentist and a photographer wore the splint mostly all day at work. Other patients used the splint from thirty minutes to two hours depending on daily activities, such as computer work.

According to the post wear assessments no significant changes of thumb opposition, VAS for pain, or grip and pinch strength were noted. The self-report questionnaire that records physical function and symptoms showed significant improvement, indicating the patients were able to function at a higher level with this splint. Eleven participants answered the questionnaire

on comfort level and user friendliness of the thumb splint, stating they found the brace always or often pleasant to wear. The functional use of the splint

## Patients scored functional use of the splint good to excellent.

scored from very good to excellent. All patients would recommend this brace to patients with a similar problem (Table 1). The brace was scored on the visual analogue scale (range 0-10, 10 is excellent) with a mean score of 8.16 (SD 0.59). In the diary notes, patients mentioned that the brace gave good support, significant freedom of movement, was usable under a glove, could be used during wet activities and was handy to take with them because of its small size.

Results of the field test as well as patients' recommen-

dations were taken into consideration in finalizing the Push CMC brace design. In addition, the final splint design was subjected to inhouse testing to assure the splint met acceptable standards for the criteria such as durability and heat tolerance.

#### Table 1: Patient's response to questions about splint comfort and user friendliness (n=11)

Questions	Scores (%)				
The splint was comfortable to wear	Always 32%	Often 68%	Sometimes 0%	Never 0%	
The splint allowed function of my hand/thumb	Perfect 55%	Good 45%	Fair 0%	Moderate 0%	Poor 0%
While wearing the splint my thumb feels	Stable 95%	Unstable 5%			
I would recommend the splint to others	Yes 100%	No 0%			

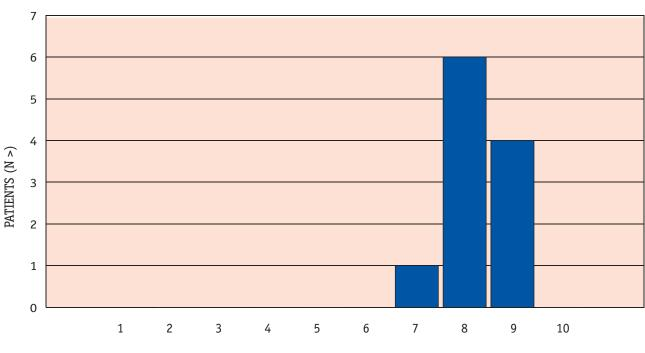

 Table 2: Patients final score (10 = excellent, n=11)

FINAL SCORE (0-10, 10 is excellent)

#### **CONCLUSIONS AND RECOMMENDATIONS**

The authors find the final Push brace design highly desirable. Ms. Koekebakker feels the Push CMC brace is a

The Push brace meets the criteria of providing precise stability while allowing maximum mobility of the surrounding joints. break-through in the treatment of thumb CMC joint pathology, optimally supporting the thumb CMC joint while leaving other joints completely free. She was impressed by the ability of the splint to be comfortably worn by her

patients while maintaining thumb function. One participant, a dentist, was able to fully execute all activities in his dental practice while wearing the splint and using gloves.

Ms. Colditz, having designed the small custom-fitted design discussed above, finds the Push splint to be an exceptional design. It is the only manufactured splint that can be custom fitted around the thenar muscles to precisely stabilize the thumb CMC joint while also allowing full mobility of the surrounding joints. She feels this design will change the current splinting approach to thumb CMC osteoarthritis.

#### REFERENCES

- Barron OA, Glickel SZ, Eaton RG. Basal joint arthritis of the thumb. J Am Acad Orthop Surg 2000;8(5):314-323.
- Pai S, Talwalkar S, Hayton M. Presentation and management of arthritis affecting the trapeziometacarpal joint. Acta Ortho Belg 2006;72:3-10.
- Van Heest A, Kallemeier P. Thumb carpal metacarpal arthritis. J Am Acad Orthop Surg 2008;16:140-151.
- Pellegrini VDJ. Osteoarthritis at the base of the thumb. Orthop Clin North Am 1992;23(1):83-102.
- 5. Kuczynski K. Carpometacarpal joint of the human thumb. J Anat 1974;118(1):119-126.
- Pellegrini VDJ. Pathomechanics of the thumb trapeziometacarpal joint. Hand Clin 2001;17(2):175-184.
- 7. Leversedge FJ. Anatomy and pathomechanics of the thumb. Hand Clin 2008;24:219-229.
- King JA, Tomaino MM. Surgical treatment of the rheumatoid thumb. Hand Clin 2001;17(2):275-289.
- Bettinger P, Berger RA. Functional ligamentous anatomy of the trapezium and trapeziometacarpal joint (gross and arthroscopic). Hand Clin 2001;17(2):151-168.
- Bojsen-Møller F. Osteoligamentous guidance of the movements of the human thumb. Am J Anat 1976;147(1):71-80.
- Kuczynski K. Configuration of the articular surfaces of the carpometacarpal joint of the thumb. Handchir Mikrochir Plast Chir 1983;15(3):191-193.
- 12. Dorland's Medical Dictionary [online] 2010.
- National Collaborating Centre for Chronic Conditions. Osteoarthritis: national clinical guideline for care and management in adults. London: Royal College of Physicians, 2008.
- Zhang Y, Niu J, Kelly-Hayes M, et al. Prevalance of symptomatic hand osteoarthritis and its impact on functional status among the elderly: The Framingham Study. Am J Epidemiol 2002;156(11):1021-1027.
- 15. Dias R, Chandrasenan V, Burke F. Basal thumb arthritis. Postgrad Med J 2007;83:40-43.

- Poole JU, Pellegrini VDJ. Arthritis of the thumb basal joint complex. J Hand Ther 2000;13(2):91-107.
- 17. Swigart CR. Arthritis of the base of the thumb. Curr Rev Musculoskelet 2008;1:142-146.
- Armstrong A, Hunter JDT. The prelevance of degenerative arthritis of the base of the thumb in postmenopausal women. J Hand Surg Am. 1994;24A(1):340-341.
- Eaton RG, Glickel SZ. Trapeziometacarpal osteoarthritis: staging as a rationale for treatment. Hand Clin 1987;3(4):455-471.
- Sonne-Holm S, Jacobsen S. Osteoarthritis of the first carpometacarpal joint: a study of radiology and clinical epidemiology. Results from the Copenhagen osteoarthritis study. Osteoarth Cart 2006;14:496-500.
- Fontana L, Neel S, Claise J-M, Ughetto S, Catilina P. Osteoarthritis of the thumb carpometacarpal joint in women and occupational risk factors: a case-control study. J Hand Sur Am. 2007;32A(4):459-456.
- Dahaghin S, Bierma-Zeinstra S, Ginai A, et al. Prevalence and pattern of radiographic hand osteoarthritis and association with pain and disability (the Rotterdam study). Ann Rheum Dis 2005;64(5):682-687.
- Haara M, Heliövaara M, Kröger H, et al. Osteoarthritis in the carpometacarpal joint of the thumb. Prevalance and associations with disability and mortality. J Bone Joint Surg 2004;86-A(7):1452-1457.
- Murphy N, Dasari B, Adams J. A review of osteoarthritis of the trapeziometacarpal joint (TMJ). Jour Rheum Occup Ther 2009;24(1):8-11.
- 25. Wilder F, Barrett J, Farina E. Joint-specific prevalance of osteoarthritis of the hand. Osteoarth Cartilage 2006;14(9):953-957.
- 26. Dziedzic K, Thomas E, Hill S, Wilkie R, Peat G, Croft P. The impact of musuloskeletal hand problems in older adults: findings from the North Staffordshire Osteoarthritis Project (NorstOP). Rheumatology 2007;46:963-967.
- Terrono AL, Nalebuff EA, Philips CA. The rheumatoid thumb. In: Hunter JM, Mackin EJ, Callahan AD, editors. Rehabilitation of the Hand. 4 ed. St. Louis: Mosby-Year Book, Inc.; 1995:1329-1343.

- Pellegrini VDJ. The basal articulations of the thumb: pain, instability, and osteoarthritis. In: Peimer CA, editor. Surgery of the hand and upper extremity. New York: McGraw-Hill; 1996:1019-1042.
- 29. Zhang W, Doherty M, Leeb B et al. EULAR evidence based recommendations for the diagnosis of hand osteoarthritis-report of task force of the EULAR Standing Committee for International Clinical Studies Including Therapeutics (ESCISIT). Ann Rheum Dis 2007;66:377-388.
- Boustedt C, Nordenskiöld U, Lundgren Nilsson A. Effects of a hand-joint protection programme with an addition of splinting and exercise. Clin Rheumatol 2009;28:793-799.
- 31. Berggren M, Joost-Davidsson A, Lindstrand J, Nylander G, Povlsen B. Reduction in the need for operation after conservative treatment of osteoarthritis of the first carpometacarpal joint: a seven year prospective study. Scand J Plast Reconstr Hand Surg 2001;35:415-417.
- Swigart C, Eaton R, Glickel S, Johnson C. Splinting in the treatment of arthritis of the first carpometacarpal joint. J Hand Surg Am. 1999;24A(10):86-91.
- 33. Weiss S, LaStayo P, Mills A, Bramlet D. Prospective analysis of splinting the first carpometacarpal joint: an objective, subjective and radiographic assessment. J Hand Ther 2000;13(3):218-227.
- Weiss S, LaStayo P, Mills A, Bramlet D. Splinting the degenerative basal joint: Custom-made or prefabricated neoprene? J Hand Ther 2004;17(4):401-406.
- 35. Egan M, Brousseau L. Splinting for osteoarthritis of the carpometacarpal joint: review of the evidence. Am J Occup Ther 2007;61(1):70-78.
- Rannou F, Dimet J, Boutron I, et al. Splint for base-of-thumb osteoarthritis. Annals Int Med 2009;150(10):661-669.
- Wajon A. Clinical splinting successes: the thumb "strap splint" for dynamic stability of the trapeziometacarpal joint. J Hand Ther 2000;13(3):236-237.

- Wajon A, Ada L. No difference between two splint and exercise regimens for people with osteoarthritis of the thumb: A randomised controlled trial. Aust J Physio 2005;51:245-249.
- 39. Carreira A, Jones A, Natour J. Assessment of the effectiveness of a functional splint for osteoarthritis of the trapeziometacarpal joint of the dominant hand: a randomized controlled study. J Rehabil Med 2010;42:469-474.
- 40. Valdes KA, Marik T. A systematic review of conservative interventions for osteoarthritis of the hand. J Hand Ther 2010;23(4):334-351.
- 41. Sarmiento A. Functional fracture bracing: an update. Instr Course Lect 1987;36:371-376.
- 42. Segal R, Avrahami E, Lebdinski E, et al. The impact of hemiparalysis on the expression of osteoarthritis. Arthritis Rheum 1998;41:2249-2256.
- Colditz JC. Anatomic considerations for splinting the thumb. In: Hunter JM, Mackin EJ, Callahan AD, editors. Rehabilitation of the hand. 4th ed. St. Louis: Mosby; 1995:1161-1172.
- 44. Colditz JC. The biomechanics of a thumb CMC immobilization splint: design and fitting. Jour Hand Ther 2000;13:228-235.
- 45. Carlsson AM. Assessment of chronic pain. I. Aspects of the reliability and validity of the visual scale. Pain 1983;16(1):87-101.
- 46. Kapandji A. Clinical evaluation of the thumb's opposition. J Hand Ther 1992;5:102-106.
- 47. American Society of Hand Therapists. Clinical assessment recommendations. Garner, NC: American Society of Hand Therapists; 1981.
- Mathiowetz V, Weber K, Volland G, Kashman N. Reliability and validity of grip and pinch strength evaluations. J Hand Surg 1984;9A:222-226.

#### About the Authors

- Judy Colditz is an internationally recognized expert on hand therapy who has written numerous articles, chapters and given papers and workshops in more than 24 countries. Currently Ms. Colditz develops educational DVD/CD modules for hand therapists. In her 38 years of experience she has focused on the problems of the CMC thumb joint. Ms. Colditz is past president of both the American Society of Hand Therapists and the International Federation of Societies for Hand Therapy.
- **Nettie Koekebakker** is a Certified Hand Therapist in the Netherlands who has worked in the Academic Medical Centre in Amsterdam for 30 years and for the last 20 years has specialized as a hand therapist. Since 2007 she has worked at 4hands, a private hand therapy clinic in Amsterdam. Ms. Koekebakker is an active member of the Dutch Association of Hand Therapists.

Colditz JC, Koekebakker N. (2010) A New Splint Design for the Thumb CMC Joint [White Paper] published by Nea International bv / Push Braces, Maastricht-Airport, the Netherlands, www.push.eu